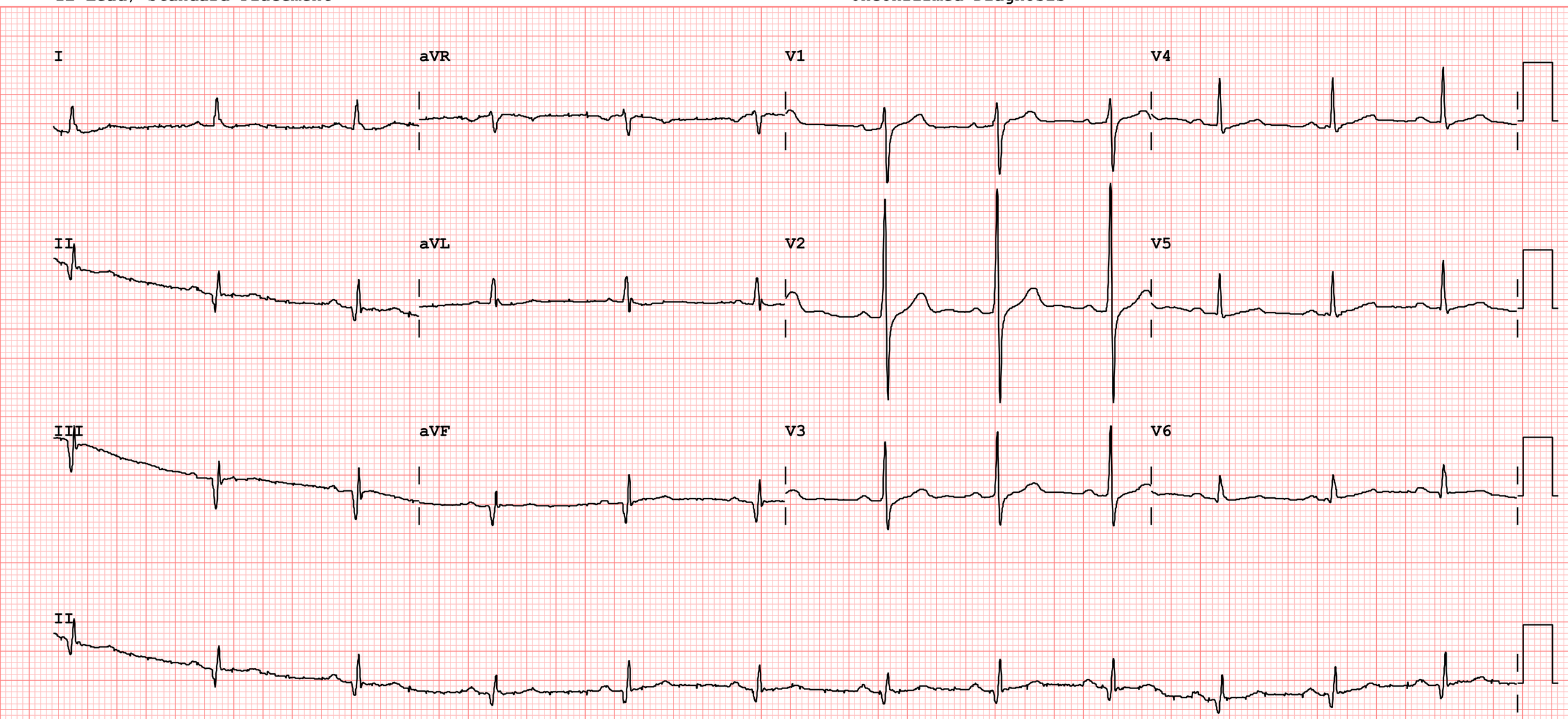
THALLAPALLY RAVINDER 13/08/2021 10:38:46

57 Years Male SRINIVASA HEART CENTRE,HNK,WGL.

Rate	71	. SINUS RHYTHM	normal P axis, V-rate 50- 99
RR	845	. ABNORMAL R-WAVE PROGRESSION, EARLY TRANSITION	QRS area>0 in V2
PR	162	. INFERIOR INFARCT, OLD	Q >35mS, II III aVF
QRSD	93	. BASELINE WANDER IN LEAD(S) II,III,aVF	
QT	366		
QTcB	398		
QTcF	387		
--AXIS--			
P	46		
QRS	-18		
T	64		

- ABNORMAL ECG -

12 Lead; Standard Placement Unconfirmed Diagnosis



Device: Speed: 25 mm/sec Limb: 10 mm/mV Chest: 10.0 mm/mV F 60~ 0.15-150 Hz 100B CL P?